

Sheep brain dissection worksheet

Identify and label as many as possible:

A-F: thalamus; pineal gland; frontal lobe; occipital lobe; parietal lobe; lateral ventricle

Fill in the boxes: optic chiasm; midbrain; pons; medulla; hypothalamus; corpus callosum; spinal cord.

- A. _____
- B. _____
- C. _____
- D. _____
- E. _____
- F. _____



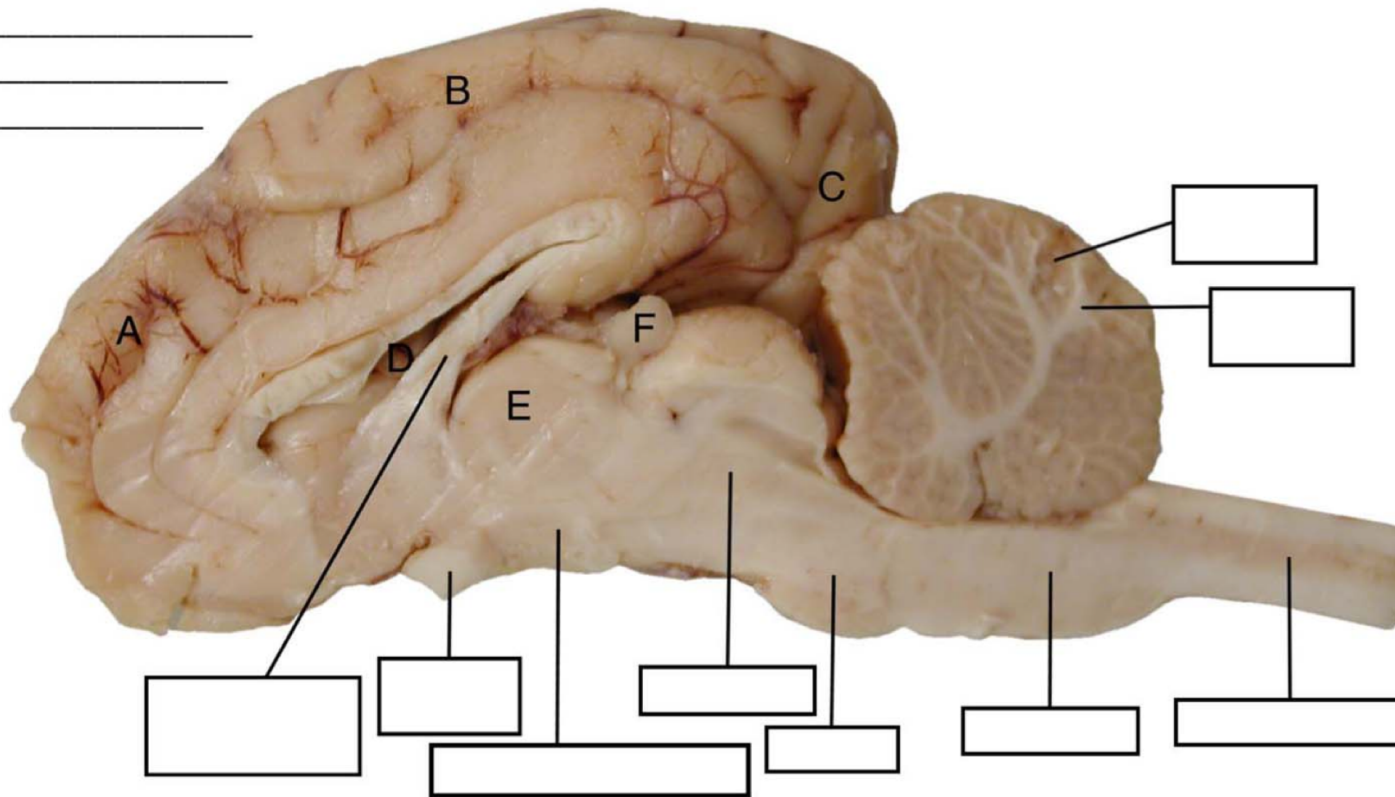

In the cerebellum label gray matter and white matter